Journal of Preventive Epidemiology

Is software method helpful for detection of angiogenesis in breast tissue slides?

Soheila Sayad¹¹⁰, Mahshid Panahi², Reza Nekouian^{3,4*}¹⁰, Saed Sayad⁵

¹Department of Breast Surgery, Firoozgar Clinical Research Development Center, Iran University of Medical Sciences, Tehran, Iran

²Department of Pathology, Firoozgar Clinical Research Development Center, Iran University of Medical Sciences, Tehran, Iran ³Pediatric Growth and Development Research Center, Institute of Endocrinology and Metabolism, Iran University of Medical Sciences, Tehran, Iran

⁴Department of Medical Biotechnology, Iran University of Medical Sciences, Tehran, Iran

⁵Department of Computer Science, Rutgers University, New Jersey, USA

Correspondence to:

Reza Nekouian, Email: nekouian.r@lums.ac.ir

Received: xx August 2018 Accepted: xx October 2018 ePublished: xx November 2018

Keywords: Angiogenesis, Breast cancer, Software model

Citation: Sayad S, Panahi M, Nekouian R, Sayad S. Is software method helpful for detection of angiogenesis in breast tissue slides? J Prev Epidemiol. 2019;4(2):e16.



Core tip

Sustained angiogenesis is a hallmark of solid tumors. Nowadays, a lot of studies are conducted to investigate angiogenesis and angiogenic pathways. There are many anticancer agents targeting these pathways. However, there is not a clinical method to detect or quantify angiogenesis. In ImageJ software, color threshold of angiogenesis can be defined. However, this method is not specific for hematoxylin and eosin stained slides.

Subject to the second second second solid tumor is a solid tumor second second

Nowadays, a lot of studies are conducted to investigate angiogenesis and angiogenic pathways. There are many anticancer agents targeting these pathways (6). However, there is not a clinical method to detect or quantify angiogenesis. A simple and low-cost method is to study hematoxylin and eosin (H&E) stained slides of tumors by software. Therefore, we conducted a study on the slides of breast cancer, breast fibroadenoma and breast normal tissues.

The Java-based program ImageJ (provided by National Institute of Health, Fiji version) was used. Color thresholds were defined for red blood cells (RBC) and vessel sections based on a lymph node slide because of more obvious angiogenesis. According to this, the color threshold for RBCs was defined as 13-26 and the color threshold for vessel sections was defined as 220-255 (Figure 1). The percentage of the color between the thresholds interval was calculated (Table 1). Receiver operating characteristics (ROC) curve showed that the method is not a diagnostic tool for detection of malignant

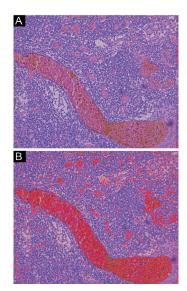

Figure 1. Defining color threshold in slide of an axillary lymph node. A) Before using threshold; B) after using threshold.

Copyright © 2019 The Author(s); Published by Society of Diabetic Nephropathy Prevention. This is an open-access article distributed under the terms of the Creative Commons Attribution License (http://creativecommons.org/licenses/by/4.0), which permits unrestricted use, distribution, and reproduction in any medium, provided the original work is properly cited.

Table 1. Percentage	of color	threshold	intervals in	some slides

Code	Group	Threshold (13-26) %	Threshold (220-255) %
#1	Cancer	0.860	4.073
#2	Cancer	0.993	3.063
#3	Cancer	1.27	3.554
#4	Cancer	0.750	9.331
#5	Cancer	0.304	12.079
#6	Cancer	1.330	10.796
#7	Cancer	0.132	3.517
#8	Cancer	0.307	1.660
#9	Cancer	1.581	15.113
#10	Cancer	3.325	8.131
#11	Cancer	1.104	15.450
#12	Benign	0.062	0.625
#13	Benign	0.249	1.877
#14	Benign	0.446	4.144
#15	Benign	1.490	6.233
#16	Benign	0.753	6.499
#17	Benign	0.981	12.853

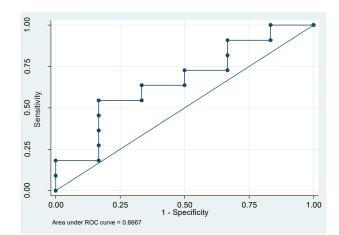

Figure 2. ROC curve analysis for diagnostic accuracy of using angiogenesis color threshold for detection of malignant breast tissues.

with ethical registration number IR.IUMS.REC.1397.983.

References

- 1. Szasz O, Vincze G, Szigeti GP, Benyo Z, Szasz A. An allometric approach of tumor-angiogenesis. Med hypotheses. 2018;116:74-8. doi: 10.1016/j.mehy.2018.03.015
- Bussard KM, Mutkus L, Stumpf K, Gomez-Manzano C, Marini FC. Tumor-associated stromal cells as key contributors to the tumor microenvironment. Breast Cancer Res. 2016;18:84. doi: 10.1186/s13058-016-0740-2
- Sosa V, Moliné T, Somoza R, Paciucci R, Kondoh H, LLeonart ME. Oxidative stress and cancer: an overview. Ageing research reviews. 2013;12:376-90. doi: 10.1016/j.arr.2012.10.004
- Barroso-Sousa R, Metzger-Filho O. Differences between invasive lobular and invasive ductal carcinoma of the breast: results and therapeutic implications. Therap Adv Med Oncol. 2016;8:261-6. doi: 10.1177/1758834016644156
- Abu-Rahmeh Z, Nseir W, Naroditzky I. Invasive ductal carcinoma within fibroadenoma and lung metastases. Int J Gen Med. 2012;5:19-21. doi: 10.2147/IJGM.S26115
- Smith NR, Wedge SR, Pommier A, Barry ST. Mechanisms that influence tumour response to VEGF-pathway inhibitors. Biochem Soc Trans. 2014;42:1601-7. doi: 10.1042/ BST20140261.

and benign tissues of breast (Figure 2).

The present method can be used as a nonspecific tool for detection of angiogenesis. However, its diagnostic accuracy should be studied in further examples. Other software such as Motic Image Plus can also be used. Using more specific staining methods may be helpful, because H&E staining is not accurate enough.

Authors' contribution

SS; sample collection and clinical consult. MP; pathological study of the slides. RN; design and manuscript draft. All authors read and signed the final paper. SS; bioinformatics and analysis consult.

Conflicts of interest

The authors declare that there is no conflict of interest.

Ethical consideration

Ethical issues (including plagiarism, data fabrication, double publication) have been completely observed by the authors.

Funding/Support

This study was supported by Iran University of Medical Sciences